

International Research Journal of Gastroenterology and Hepatology

Volume 6, Issue 2, Page 30-35, 2023; Article no.IRJGH.98715

Evaluation of the Hepatotoxic and Nephrotoxic Potential of Methanol Leaf Extract of Lantana camara

Elizabeth Obioma Nweke ^{a*} Ebere Lolly Mbanaso ^b, Kelechi Collins Owuka ^a, Precious Ebisintei ^c and Ubani Clement Dimgba ^b

 ^a Department of Human Anatomy, Chukwuemeka Odumegwu Ojukwu University Uli, Anambra State, Nigeria.
 ^b Department of Human Physiology, Faculty of Basic Medical Sciences, Abia State University, Uturu,

Nigeria. [°] Department of Biological Sciences, University of Toru-Orua, Sagbama, Bayelsa State, Nigeria.

Authors' contributions

This work was carried out in collaboration among all authors. All authors read and approved the final manuscript.

Article Information

Open Peer Review History:

This journal follows the Advanced Open Peer Review policy. Identity of the Reviewers, Editor(s) and additional Reviewers, peer review comments, different versions of the manuscript, comments of the editors, etc are available here: https://www.sdiarticle5.com/review-history/98715

Original Research Article

Received: 15/02/2023 Accepted: 17/04/2023 Published: 01/05/2023

ABSTRACT

Owing to its extensive blood supply and significant role in metabolism, the liver is particularly susceptible to xenobiotics. Thus, it is exposed to high doses of the toxicant or toxic metabolites. The kidney is highly susceptible to toxicants because a high volume of blood flows through the organ and it filters large amounts of toxins which can concentrate in the kidney tubules. Thus, the aim of this work was to evaluate the hepatotoxic potential of methanol leaf extract of *Lantana camara*. Freshly harvested leaf of *L. camara* was processed into fine powder. Exactly 500 g of powdered plant sample was soaked in methanol for 72 h. Twenty adult male Wistar rats were

Int. Res. J. Gastroent. Hepatol., vol. 6, no. 2, pp. 30-35, 2023

^{*}Corresponding author: E-mail: lizyobionmank@gmail.com;

divided into four groups of five rats each. **Group 1** was the normal control and was administered 2 ml of distilled water, **Groups 2-4** were administered 100, 200, and 400 mg/kg of methanol Leaf extract of *Lantana camara* (MLELC) for 28 days during which animals were weighed weekly. At the termination of the administration of extract, the rats were sacrificed and blood sample collected and analysed for the activities of AST, ALT and ALP as well as the level of serum creatinine and urea using standard procedures. There was no significant (P>0.05) difference in the creatinine levels of rats administered extract and that reported for the normal control. The body weight of rats recorded at the 4th week of administration of was significantly (P<0.05) higher than that reported at week 0. The liver weight of rats administered 100 mg/kg MLELC was not significantly (P<0.05) different from that reported for the normal control. Similar observation was made on the kidney. The activities of the AST, ALT and ALP in rats administered MLELC were significantly (P<0.05) higher than that reported for the normal control. In conclusion, it can be deduced from this study that *Lantana camara*, though a useful therapeutic plant, is toxic and must be applied with caution.

Keywords: Blood; toxic; Lantana camara; creatinine; urea.

1. INTRODUCTION

Plant based therapeutics dates back to prehistoric times and have served mankind through all ages evident by the fact that an estimated 80% of the global population sources medical supports from plant based medicinal preparations [1] an observation supported by a widely held irrational impression among users which appears to have exonerated plant based therapies from deleterious side effects [2], a notion which has oftentimes been implicated in the abuse of such preparations and their attendant consequences which sometimes may be fatal [3].

"The liver, an essential organ that is saddled with the task of metabolism, is prone to injury orchestrated by xenobiotics metabolism which can translate to mild elevation of liver enzymes and sometimes fulminated liver failure. On the other hand, the kidney another important organ of the body which is also highly susceptible to the deleterious effects of toxicants owing the high volume of blood that passes through it, thereby predisposing it to huge amount of toxins with potential to concentrate in the kidney tubules. Nephrotoxicity can result to systemic toxicity causing decreased ability to excrete wastes, inability to maintain body fluid and electrolyte balance" [4].

"Lantana camara Linn is a flowering ornamental as well as an essential oil producing plant belonging to the family *Verbenaceae* L. Its significance in the trado-medicinal practices is widely known and appreciated [5]. *"Lantana camara* is characterized by an ovate, tough, greenish leaf with a size 2-10 cm (length) and 2-6 cm (width). Medicinally, the plant has been employed extensively in the treatment of ailments such as cancer, tumors, tetanus, cuts, eczema, measles, chickenpox, fevers, rheumatism, and asthma [6]. Thus, it is imperative to probe the potential toxic effect of using *L. camara* on certain critical organs of the body.

Over the years, biochemical markers have been extensively employed to accurately diagnose and assess the risk and consequent adoption of therapies that will improve clinical outcomes. More precisely, creatinine and urea as well as the liver enzymes are among the most dependable markers of renal and hepatic functions that have been widely explored in toxicological studies [7].

2. MATERIALS AND METHODS

2.1 Collection of Plant Materials

Fresh leaves of *Lantana camara* were harvested from a farm in Afikpo North Local Government Area of Ebonyi State. The leaves were subsequently conveyed to the herbarium unit of the Department of Forestry, Michael Okpara University of Agriculture Umudike, South-Eastern Nigeria in a black polythene bag.

2.2 Sample Preparation

Leaves of *L* camara were thoroughly washed and afterwards dried at room temperature for six days. With the aid of a grinding machine, the dry *L*. camara leaves were ground to fine powder.

The resulting powdered sample was preserved in a moisture free, air-tight container. Exactly 500 g of powdered plant sample was steeped in 96% methanol for 72 h. The resulting extract was filtered and concentrated using a rotary evaporator. The residue obtained was dried in desiccator.

2.3 Animals

Adult male Wistar rats weighing between 150-180 g were purchased from the Animal House of Akunu Ibiam Federal Polytechnic Afikpo, Unwana. The rats were housed and maintained in well ventilated transparent plastic cages under standard laboratory conditions and were allowed unrestricted access to food and water. The rats were acclimatized for two weeks before the commencement of experiment.

2.4 Median Lethal Dose 50% (LD50%)

LD 50% was conducted in two phases. In the first phase, nine rats were divided into three groups of three rats each subsequently administered 10, 100 and 1000 mg/kg of methanol extract of *L. camara* by oral intubation. Animals were observed for 24 h for signs of toxicity. After it was observed that none of animals died, another three groups of one rat each was each administered 1600, 2900 and 5000 mg/kg of extract and animals observed for 48 h for signs of toxicity [8].

2.5 Animal Grouping

Twenty adult rats were divided into four groups of five rats and treatment administered as follows:

Group I (Normal Control): Rats were administered 2 mL of distilled water

Group II: Animals were administered 100 mg/kg of MLELC

Group III: Animals were administered 200 mg/kg of MLELC

Group IV: Animals were administered 400 mg/kg of MLELC

Administration of extract lasted for 28 days during which their body weights were recorded

on weekly basis. The animals were humanely sacrificed by cervical dislocation. Organs (kidney and liver) where harvested while blood sample was collected in appropriate containers.

2.6 Determination of Liver Enzyme Activity

2.6.1 Biochemical analysis

Liver and kidney function tests were performed using exactly 2 mL of blood introduced into the EDTA tube centrifuged at 4,000 rpm for 15 min. The resulting plasma was stored for analysis. Kits were used to determine the activity of aspartate aminotransferase (AST), alanine transaminase (ALT), alkaline phosphatase (ALP) as well as the levels of urea, and creatinine [9].

2.6.2 Weekly body weight measurement

Animals were weighed at the start of the study which was considered day 0 and was continued for four weeks on weekly basis.

2.6.3 Organ weight measurement

Liver and kidney harvested from rats on the 28th day of the study were suspended in saline soaked gauze pad to retard dryness. Their weights were determined (paired organs were weighed together) to one decimal place and calculated for organ body weight ratio [10] using the formulae below.

Organ weight ratio =
$$\frac{\text{Organ weight (g)}}{\text{Body weight (g)}} \times 100$$

2.7 Statistical Analysis

Data obtained were expressed as Mean \pm Standard Deviation with the aid of SPSS (Ver. 23). Data were analysed using one way Analysis of Variance (ANOVA). Differences in mean were compared using Duncan Multiple Test Range. *P-values* less than 0.05 were considered statistically significant.

 Table 1. Selected kidney function markers of Rats administered methanol leaf extract of

 Lantana camara

Groups	Creatinine (mg/dl)	Urea (mg/dl)
Group 1(Normal Control)	0.64±0.01 ^a	24.86±0.10 ^a
Group 2 (100 mg/kg) MLELC	0.65±0.01 ^a	26.06±0.23 ^{ab}
Group 3 (200 mg/kg) MLELC	0.74±0.01 ^a	27.31±2.36 ^{ab}
Group 4 (400 mg/kg) MLELC	0.63 ± 0.05^{a}	21.42±1.34 ^a

Results are expressed as mean \pm standard deviation of five determinations. Value with the same superscript in a column are not significantly (P<0.05) different

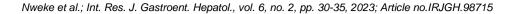

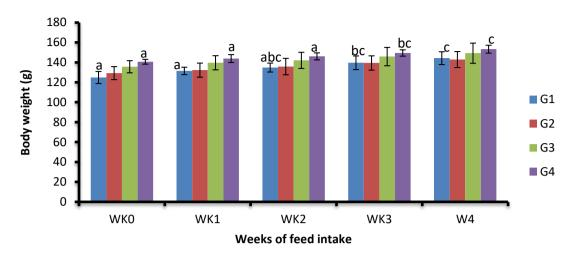

Fig. 1. Body weight of rats fed methanol leaf extract of Lantana camara

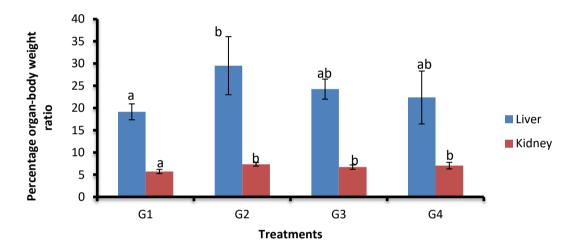

Fig. 2. Percentage organ-body weight of rats administered methanol leaf extract of Lantana camara

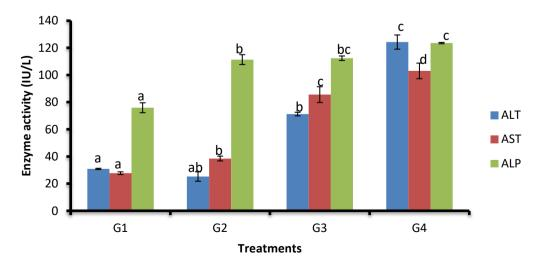

Fig. 3. Liver enzyme activity in rats administered methanol leaf extract of L. camara

3. RESULTS AND DISCUSSION

Hepatotoxicity is the toxicity that relates mainly to the liver. Owing to its involvement in metabolism, the liver is primarily prone to xenobiotics attacks as it is exposed to high doses of the toxicant or its toxic metabolites. The kidney is highly susceptible to toxicants because a high volume of blood flows through it and it filters large amounts of toxins which can concentrate in the kidney tubules. Ingestion of a toxic substance can adversely impact body weight and a declined body weight under such a situation could be indicative of an appreciable level of toxicity [11]. Furthermore, organ/body weight ratio can be relied upon to identify and evaluate toxicity of a substance [12]. The liver and kidney are some of major organs affected by metabolic reactions triggered by toxicants [13]. Table 1 shows the two markers of kidney functions (Urea and Creatinine) indicating that there was no significant (P>0.05) difference in the creatinine levels of rats administered extract and that reported for the normal control. Fig. 1 shows the body weight of rats administered extract showing that body weight of rats recorded at the 4th week was significantly (P<0.05) higher than that reported at week 0. Fig. 2 shows organ-body weight ratio indicating that the liver weight of rats administered extract 100 g of extract was not significantly (P>0.05) different from that reported for rats administered 200 mg/kg and 400 mg/kg of extract which in turn was not significantly (P>0.05) different from that reported for the normal control. Kidney weight of rats was not significantly (P>0.05) different from that reported for the control. The activity of the AST, ALT and ALP in rats administered extract was significantly (P>0.05) higher than that reported for the normal control. The increased activity of the liver enzymes following administration of methanol leaf extract of Lantana camara could be attributed to the damage to hepatocytes orchestrated by the toxicity of lantadene A and B, pentacyclic triterpenoid toxins which are reportedly present in the leaf. This is consistent with the finding of Kellerman et al. 2005 which showed that Lantana species can induce hepatogenous photosensitization in livestock.

4. CONCLUSION

Through this study, it has been revealed that *Lantana camara* leaf extract has the potential to induce liver and kidney damage. Hence, its usage in the treatment of diseases must be done with extreme caution.

CONSENT

It is not applicable.

ETHICAL APPROVAL

It is not applicable.

COMPETING INTERESTS

Authors have declared that no competing interests exist.

REFERENCES

- Shri JNM. Ginger: It's Role in Xenobiotic Metabolism, ICMR Bulletin. 2003;33(6):57-63.
- 2. Said O, Khalil K, Fulder S, Azaizeh H. Ethnobotanical survey of medicinal herbs of the Middle Eastern region. J Ethnopharmacol. 2002;83:251-65
- 3. Deng JF. Clinical toxicity of herbal medicine in Taiwan, 7th International Conference on Health Problems Related to the Chinese; 1994.
- 4. Jones AL. Anatomy of the normal liver. In: Zakin D, Boyer TD, Eds. Hepatology: A textbook of liver disease, 3rd ed. Philadelphia: WB Saunders, 1996:3-32.
- 5. Joy JM, Vamsi S, Satish C, Nagaveni K. *Lantana camara* Linn: A review. Int. J. Phytother. 2012;2:66–73.
- 6. Kruade NP, Jeitak V, Kaul VK, Sharma OP. Chemical composition and antibacterial activity of essential oils of *Lantana camara*, *Ageratum houstonianum* and *Eupatorium adenophorum*. Pharm. Biol. 2010;48:539-544.
- Shivaraj G, Prakash BD, Shruthi SK, Vinayak VH, Avinash AKM, Sonal NV. Markers of renal function tests. N. Am. J. Med. Sci. 2010;2:4.
- Day MD, Wiley CJ, Playford J, Zalucki MP. Lantana: current management status and future prospects. Australian Centre for International Agricultural Research Canberra Monograph; 2003.
- Akhtar N, Srivastara MK, Raizada RB. Assessment of chlorpyrifos toxicity on certain organs in rat, *Rattus norvegicus*. J Environ Biol. 2009;30(6):1047-1053.
- Rodríguez-Lara A, Mesa MD, Aragón-Vela J, Casuso RA, Vázquez CC, Zúñiga JM. et al. Acute/Subacute and sub-chronic oral toxicity of a hidroxytyrosol-rich virgin olive oil extract. Nutrients. 2019;11(9):2133.

Nweke et al.; Int. Res. J. Gastroent. Hepatol., vol. 6, no. 2, pp. 30-35, 2023; Article no.IRJGH.98715

- 11. Nirogi R, Goyal VK, Jana S, Pandey SK. Gothi A. What suits best for organ weight analysis: Review of relationship between organ weight and body/brain weight for rodent toxicity studies. Int J Pharm Sci Res. 2014;5(4):1525e1532.
- 12. Piao Y, Liu Y, Xie X. Change trends of organ weight background data in sprague

dawley rats at different ages. J Toxicol Pathol. 2013:29-34.

 Kellerman TS, Coetzer JAW, Naudé TW and Botha CJ. *Lantana camara*, In: Ibid. (Eds), Plant Poisonings and Mycotoxicoses of Livestock in Southern Africa. 2nd ed. University of Oxford, Oxford. 2005:24-26.

© 2023 Nweke et al.; This is an Open Access article distributed under the terms of the Creative Commons Attribution License (http://creativecommons.org/licenses/by/4.0), which permits unrestricted use, distribution, and reproduction in any medium, provided the original work is properly cited.

Peer-review history: The peer review history for this paper can be accessed here: https://www.sdiarticle5.com/review-history/98715