

Journal of Pharmaceutical Research International

33(63A): 267-273, 2021; Article no.JPRI.75831 ISSN: 2456-9119 (Past name: British Journal of Pharmaceutical Research, Past ISSN: 2231-2919, NLM ID: 101631759)

Cytohistological Correlation of Palpable Breast Lesions in a Tertiary Care Centre – A Retrospective Study

Lakshmi Priya Asokan^{a*¥}, G. Reshmi^{a¥} and Sonti Sulochana^{a£}

^a Department of Pathology, Saveetha Medical College and Hospital, Saveetha Medical College and Hospital, Saveetha Nagar, Thandalam, Chennai 602105, Tamil Nadu, India.

Authors' contributions

This work was carried out in collaboration among all authors. All authors read and approved the final manuscript.

Article Information

DOI: 10.9734/JPRI/2021/v33i63A35244

Open Peer Review History:

This journal follows the Advanced Open Peer Review policy. Identity of the Reviewers, Editor(s) and additional Reviewers, peer review comments, different versions of the manuscript, comments of the editors, etc are available here: https://www.sdiarticle5.com/review-history/75831

Original Research Article

Received 24 October 2021 Accepted 28 December 2021 Published 29 December 2021

ABSTRACT

Background: Breast cancer is one of the leading causes of death from cancer among women. WHO reported that around 1lakh new cases of carcinoma breast are diagnosed every year in India and about 70,218 deaths due to breast cancer was estimated in Indian women every year. Early diagnosis and prompt treatment plays an important role in decreasing the mortality due to breast cancer. Presenting complaint in majority of the cases is a palpable lump in the breast. Fine needle aspiration cytology (FNAC) is a simple, fast, inexpensive method and reliable. It is being used as a first line procedure for diagnosing breast lesions

Aim: This study is aimed to examine the cytological features of FNAC done on palpable breast lesions and to correlate the results of these breast FNAC with the corresponding tissue biopsy reports. Thereby we are determining the accuracy of reporting FNAC breast lesions in our hospital. **Material and Methods:** This is a 1-year retrospective study of breast lumps seen in Department of Pathology, Saveetha Medical College, Chennai. All patients who had FNAC of breast lumps with subsequent histological confirmation over this period are included in this study. Cytological diagnosis was categorized as benign, inflammatory, suspicious for malignancy, positive for malignancy and inadequate and compared with histopathological diagnosis for correlation. Statistical analysis was done to test sensitivity specificity, positive predictive value and accuracy.

*Post Graduate;

[£]Professor;

*Corresponding author: E-mail: lakshmipriya2702@gmail.com;

Results: This is a 1-year retrospective study of breast lumps seen in Department of Pathology, Saveetha Medical College, Chennai. All patients who had FNAC of breast lumps with subsequent histological confirmation over this period are included in this study. Cytological diagnosis were categorized as benign, inflammatory, suspicious for malignancy, positive for malignancy and inadequate and compared with histopathological diagnosis for correlation. Statistical analysis was done to test sensitivity specificity, positive predictive value and accuracy

Conclusion: FNAC is a quicker, easier, inexpensive, safe and readily acceptable procedure. Though definitive specific diagnosis may not be possible by cytology, but it can be categorized and differential diagnosis can be derived. So, to conclude, Aspiration cytology can be done as a first line procedure but cannot be considered as a substitute for histopathology.

Keywords: FNAC; benign; malignant; breast cancer; histopathology.

1. INTRODUCTION

Breast cancer is one of the leading cause of death from cancer among women [1,2]. WHO reported that around 1lakh new cases of carcinoma breast are diagnosed every year in India and about 70,218 deaths due to breast cancer was estimated in Indian women every year [3]. Early diagnosis and prompt treatment plays an important role in decreasing the mortality due to breast cancer. Presenting complaint in majority of the cases is a palpable lump in the breast.

Gold standard for diagnosis of palpable breast lump is open surgical biopsy. But in the recent days minimally invasive techniques like fine needle aspiration cytology (FNAC) and core needle biopsy (CNB) have become significant to come to a diagnosis [4]. So now-a-days the gold standard for diagnosis of breast lumps is the "triple test" which consists of clinical examination, mammography and FNAC [5].

FNAC is a simple, fast, inexpensive method and is found to be reliable. It is being used as a first line procedure for diagnosing breast lesions. Major advantage is that it is rapid and reduces the frequency of open surgical biopsies [5]. Pain and haematoma formation are the few drawbacks of FNAC. Hematoma formation may interfere with the radiological assessment, so it is advisable to complete radiological investigations prior to FNAC [4]. Another setback is that there is a possibility for the smears to be acellular which hinders the cytological analysis. The diagnostic accuracy of FNAC can be improved by good aspiration technique [6]. Biopsy is advised when there is discrepancy in the triple test.

2. MATERIALS AND METHODS

A retrospective institutional audit was done in all patients with FNAC of breast lumps for a period

of 1 year at Saveetha Medical College and Hospital, Chennai, Tamilnadu. Inclusion criteria was all patients who had FNAC of breast lumps with corresponding histopathological confirmation during the study period. A detailed clinical history like family history of breast cancer in first degree relatives, previous surgery in contralateral breast mass were obtained; physical examination of both breasts and the lump was done before performing the procedure.

Fine needle aspirations were performed using 10 ml -20 ml syringe with 23 G needle. 2 or 3 smears were fixed in 95% ethyl alcohol and few were air dried and then stained with H &E (Haematoxylin and Eosin), Papanicolaou and MGG (May Grunwald Giemsa) stains.

Cytological smears were examined. The sample is considered to be adequate if it has at least six clusters of ductal epithelial cells with each cluster comprising of atleast 10 cells. The cytological diagnoses of the cases were then categorized into one of five diagnostic categories according to Yokohama system for reporting breast FNAC.

- 1. Unsatisfactory
- 2. Benign
- 3. Atypical
- 4. Suspicious
- 5. Malignant

By using this reporting system, the pathologist is able to demonstrate some degree of diagnostic certainty and is able to make a diagnosis and advise the surgeon to plan the treatment [7].

Benign and malignant lesions were distinguished based on the following cyto-morphological characteristics: 1. Dyscohesive cells 2. Variation in size and shape of cells 3. Changes in the nucleus 4. Increased/abnormal mitoses 5. Abnormal cytoplasmic inclusions.

3. RESULTS AND DISCUSSION

Of the total 81FNACsdone during the study period, only 56 cases had corresponding histopathological follow-up. 53(94.6%) were females and 3(5.4%) were males. The right breast was more affected- 50.1% than left breast 40.8% and bilateral breasts were affected in 8.7% cases. In 56 cases, tissue biopsies were done giving a biopsy rate of 69.1%.

Cytological diagnosis of 56 aspirations were classified into 5 categories: Inadequate 4(7.14%), Benign 43(76.7%), Atypical 3(5.35%), Suspicious for malignancy 1(1.78%) and positive for malignancy 5(8.92%). There were no false positives and 3 false negatives were observed in benign cases. Histopathological diagnosis were again classified into 5 categories: Inadequate 2 (3.57%), Benign 43(76.7%), Atypical 3(3.57%), no cases were diagnosed as Suspicious for malignancy and Positive for malignancy were 9 (16.07%). In the present study sensitivity was 66.67%, specificity was 100%, positive predictive value was100%.

The cyto-histological correlation was found to be 100% for malignant cases and 85.7% for the benign conditions.

Table 1. Positive and negative ratio

	Positive	Negative
Positive	6	0
Negative	3	47
Negative	47	
Total Pos	itives – 6	
Total Nor	ativos 17	

Total Negatives - 47 False Positives - 0 False Negatives - 3

Table 2. Data statistics

Statistic	Value
Sensitivity	66.67%
Specificity	100%
Positive Predictive Value	100%
Negative Predictive Value	93.88%
Positive LR	Infinity
Negative LR	93.88%
Accuracy	94.55%

3.1 Discussion

Franzen and Zajicek around1960s first introduced FNAC for breast aspirations at the Karolinska Hospital in Stockholm [7]. They did May-Grunwald Giemsa stains on air-dried smears for rapid interpretation and diagnosis. Despite their success, due to lack of confidence in the new procedure, surgeons' unwillingness and for the fear of tumor implantation in the needle track FNAC was not popularly used until 1980s [8].

	Т	able	3.	Diagn	ostic	results
--	---	------	----	-------	-------	---------

Diagnosis	Cytology	Histopathology
Inadequate	4 (7.14%)	2 (3.57%)
Benign	43 (76.7%)	43 (76.7%)
Atypical	3 (5.35%)	2 (3.57%)
Suspicious	1 (1.78%)	0
for		
malignancy Positive for	5 (8.92%)	9 (16.07%)
malignancy		

FNAC of the breast is a part of the triple test, clinical and which includes radiological examination in addition to FNAC. The diagnostic accuracy of FNAC increases when combined with the other two modalities [9]. However the gold standard investigation remains to be open surgical excision biopsy which accounts to almost 100% sensitivity [10]. But excision biopsv is expensive and is associated with a higher degree of morbidity as compared to FNAC and CNB. Open biopsy is cosmetically undesirable as it leaves a visible scar which may complicate mammographic follow up. And also there islonger "turn -around time" for open biopsies as compared to FNAC [11]. If the sample in FNAC is inadequate, then CNB should be done as second line method. Last option considered should be Excision biopsy [12].

The sensitivity and specificity of the results obtained by FNAC have helped for a easier management of breast lumps. Previously done studies show that the sensitivity ranges from 80% to 97% and the specificity can be up to 100% [13,14]. False-positive and false-negative results may be encountered [15]. Major cause for this discrepancy is the overlapping features of different lesions on FNAC9 [16].

FNAC done on 56 cases were reported under 5 categories according to Yokohama system for reporting breast FNAC- inadequate 4 ,benign 43, atypical 3, suspicious for malignancy 1, positive for malignancy 5. Among the 3 males cases, all were reported as gynecomastia. In this study among the 43(76.7%) benign lesions reported on FNAC, fibroadenoma was the

diagnosis made in 27 cases (62.7%). On FNAC fibroadenoma shows large branching sheets of uniform ductal epithelial cells. The characteristic diagnostic feature is the staghorn pattern and bare nuclei (Fig. 1). Common age group seen in benign lesions was 15 to 35 years.

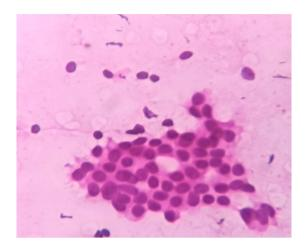

Fig. 1. Histopathology of staghorn pattern and bare nuclei

Corresponding histopathology showed the same number of benign cases i.e. 43 cases (76.7%) of

which maioritv was again fibroadenoma accounting for 24 cases (55.8%). On HPE. fibroadenoma appears to have compressed and dilated ducts with surrounding stroma. Fibroadenoma was the most common benian breast lesion reported accounting for 55.8% of total benign lesions. The findings of this study in respect to fibroadenoma correlates with study done by Stone et al. [17]. Cytohistological concordance in case of benign lesions accounted for about 85.7% which correlates with study done by pinto et al. [18].

Our study accounted for 5 cases diagnosed as malignant. Cytological features showed high cellularity with irregular clusters of atypical cells showing pleomorphic nuclei, irregular nuclear membrane and hyperchromasia. On histopathology 9 malignant cases where reported of which most common was Infiltrating Ductal Carcinoma, NOS. Our study had 100% cytohistocorrelation in case of malignancy which is a similar finding in many other studies [18-22].

We reported a case of medullary carcinoma on FNAC (Fig. 2) which turned out to be the same on histopathology (Fig 3).

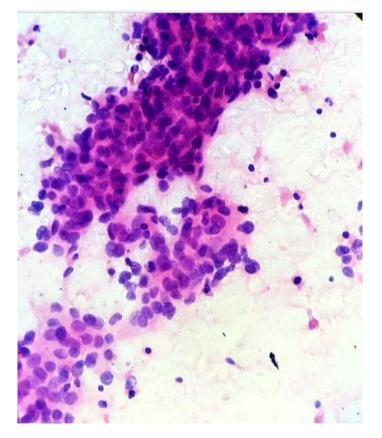

Fig. 2. Medullary carcinoma on FNAC

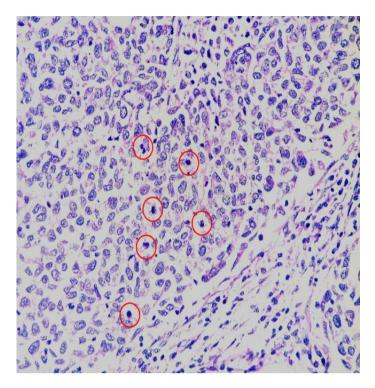

Fig. 3. Histopathology of carcinoma

The number of false negatives accounted for 3 of which 2 cases were IDC and 1 case was reported as malignant phyllodes.

Small tumor size, inadequate sampling during aspirationand hypocellularity might be the reasons for false negative cases. Most of the false negatives in our study turned out to be infiltrating ductal carcinoma which was similar to a study done by Velu ARK et al. [23,24].

Our study had a Sensitivity of 66.67%, specificity of 100%, positive predictive value of 100% which were the similar findings in many other authors [25-28].

4. CONCLUSION

FNAC is a quicker, easier, inexpensive, safe and readily acceptable procedure. Though definitive specific diagnosis may not be possible by cytology, but it can be categorized and differential diagnosis can be derived. So, to conclude Aspiration cytology can be done as a first line procedure but cannot be considered as a substitute for histopathology.

CONSENT

Details of the procedure to be performed were well explained and patient's consent was taken.

ETHICAL APPROVAL

Ethical clearance- Institutional ethics committee approval was obtained.

COMPETING INTERESTS

Authors have declared that no competing interests exist.

REFERENCES

- Rahman MZ, Islam S. Fine Needle Aspiration Cytology of Palpable Breast Lump: A Study of 1778 Cases. Surgery S12:001. DOI: 10.4172/2161- 1076.S12-001
- Obaseki DE, Olu-Edo AN, Ogunbiyi JO. Diagnostic accuracy of fine needle aspiration cytology of palpable breast masses in Benin City, Nigeria. West Afr J
- Med. 2010;29(4):259-262. PubMed.
 RashmiBawa et al. Breast Cancer in India. Int J Med Res Prof. 2015;1:27-31.
- 4. Ukah CO, Oluwasola OO. The clinical effectiveness of fine needle aspiration biopsy in patients with palpable breast lesions seen at the University College Hospital, Ibadan, Nigeria: A 10-year retrospective study. J Cytol. 2011;28(3): 111–113.

- 5. Jindal U, Singh K, Kochhar A. Fine Needle Aspiration Cytology of Breast Lumps with Histopathological Correlation: A Four Year and eight month study from rural India. Internet J Pathol. 2012;13(3).
- McManus DT, Anderson NH. Fine needle aspiration cytology of the breast. Current Diagnostic Pathology 2001;7:262-271.
- Franzen S, Zajicek J. Aspiration biopsy in the diagnosis of palpable lesions of the breast: Critical review of 3479 consecutive biopsies. Acta Radiol Ther Phys Biol. 1968;7:241–262.
- 8. Berner A, Torill Sauer T. Fine-needle Aspiration Cytology of the Breast. Ultrastruct Pathol. 2011;35(4):162–167.
- Wells CA, Ellis IO, Zakhour HD, Wilson AR. Editorial Working Party, Cytology Subgroup of the National Coordinating Commitee for Breast Cancer Screening Pathology. Guidelines for cytology procedures and reporting on fine needle aspirates of the breast. Cytopathol. 1994;5(5):316–334
- 10. Pruthi S. Detection and evaluation of a palpable breast masses. Mayo Clin Proc. 2001;76:641- 648.
- Tham T-M, Iyengar KR, Taib NA, Yip C-H. Fine Needle Aspiration Biopsy, Core Needle Biopsy or Excision Biopsy to Diagnose Breast Cancer - Which is the Ideal Method? Asian Pacific J Cancer Prev. 2009;10:155-158.
- 12. Tham T-M, Iyengar KR, Taib NA, Yip C-H. Fine Needle Aspiration Biopsy, Core Needle Biopsy or Excision Biopsy to Diagnose Breast Cancer - Which is the Ideal Method? Asian Pacific J Cancer Prev. 2009;10:155-158.
- 13. Ellis IO, Galea M, Broughton N, Locker A, Blamey RW, Elston CW. Pathological prognostic factors in breast cancer. II, Histological type. Relationship with survival in a large study with long term follow up. Histopathology. 1992;20:479-89.
- Gukas ID, Nwana EJC, Ihezue CH, Momoh JT, Obekpa PO. Tru-cut biopsy of palpable breast lesions: A practical option for pre operative diagnosis in developing countries. Cent Afr J Med. 2000;46(5):127-30.
- 15. Bukhari MH, Arshad M, Jamal S, et al. Use of fine-needle aspiration in the evaluation of breast lumps. Patholog Res Int. 2011; 2011:689521.

- Bakhos R, Selvaggi SM, DeJong S, Gordon DL, Pitale SU, Herrmann M, Wojcik EM. Fine-needle aspiration of the thyroid: Rate and causes of cytohistopathologic discordance.
- Stone AM, Shenker IR, McCarthy K. Adolescent breast masses. Am J Surg. 1977 Aug;134(2):275-7.
- Pinto RG, Kulwant S. A statistical analysis of fine needle aspiration biopsies in palpable benign (Neoplastic and nonneoplastic) breast lesions. J Cytol. 2004;21:64-7.
- Yalavarthi S, Tanikella R, Prabhala S, Tallam US. Histopathological and cytological correlation of tumors of breast. Med J DY Patil Univ. 2014;7:326-31.
- 20. Waghmare RS, Sakore SD, Rathod SB. Fine needle aspiration cytology of breast lesions and correlation with histopathology. Int J Res Med Sci. 2016; 4:4416-21.
- 21. Sinha SK, Bandyopadhyay R, Mitra RB, Chatterjee U. FNAC of breast with reference to topography and nuclear grading in malignant lesions. J Cytol. 2002;19:187–92.
- 22. Pant I, Singh PK, Singh SN, Agarwal A, Singh NB. Cytomorphologic study of palpable breast lesions and histopathologic correlation. Journal of Cytology. 2003; 20:129-132.
- 23. Velu ARK, Srinivasamurthy BC, Rani J. Cytological evaluation of benign breast lesions with histopathological correlation. Indian Journal of Pathology and Oncology. 2016;3(1):7-10.
- 24. Nguansangiam S, Jesdapatarakul S, Tangjitgamol S. Accuracy of fine needle aspiration cytology from breast masses in Thailand. Asian Pacific J Cancer Prev. 2009;10:623–6.
- 25. Scopa CD, Koukouras D, Spiliotis J, Harkoftakis J, Koureleas S, Kyriakopoulou D, Tzoracoleftherakis E. Comparison of fine needle aspiration and Tru-Cut biopsy of palpable mammary lesions. Cancer Detect Prev. 1996;20(6):620-4. [PubMed]
- Garg S, Mohan H, Bal A, Attri AK, Kochhar S. A comparative analysis of core needle biopsy and fineneedle aspiration cytology in the evaluation of palpable and mammographically detected suspicious breast lesions. Diagn Cytopathol. 2007; 35:681–9. [PubMed]

Asokan et al.; JPRI, 33(63A): 267-273, 2021; Article no.JPRI.75831

- Rubin M, Horiuchi K, Joy N. Use of fine needle aspiration for solid breast lesions is accurate and costeffective. Am J Surg. 1997;174:694–98. [PubMed]
- 28. Zuk JA, Maudsley G, Zakhour HD. Rapid reporting on fine needle aspiration of breast lumps in outpatients. J Clin Pathol. 1989;42:906–11.

© 2021 Asokan et al.; This is an Open Access article distributed under the terms of the Creative Commons Attribution License (http://creativecommons.org/licenses/by/4.0), which permits unrestricted use, distribution, and reproduction in any medium, provided the original work is properly cited.

Peer-review history: The peer review history for this paper can be accessed here: https://www.sdiarticle5.com/review-history/75831