

## Asian Journal of Research in Surgery

Volume 6, Issue 2, Page 92-96, 2023; Article no.AJRS.101644

# A Rare Case of Phytobezoar Impaction in a Giant Meckel's Diverticulum Causing Small Bowel Obstruction

# Sopan N. Jatal <sup>a\*</sup>, Sudhir Jatal <sup>b++</sup> and Sachin Ingle <sup>c#</sup>

<sup>a</sup> Jatal Hospital and Research Centre, Latur, India. <sup>b</sup> Jatal Hospital and Research Centre, Latur, Tata Hospital, Mumbai, India. <sup>c</sup> Department of Pathology, MIMSR Medical College, Latur, India.

### Authors' contributions

This work was carried out in collaboration among all authors. All authors read and approved the final manuscript.

### Article Information

**Open Peer Review History:** 

This journal follows the Advanced Open Peer Review policy. Identity of the Reviewers, Editor(s) and additional Reviewers, peer review comments, different versions of the manuscript, comments of the editors, etc are available here:

<a href="https://www.sdiarticle5.com/review-history/101644">https://www.sdiarticle5.com/review-history/101644</a>

Received: 10/04/2023 Accepted: 14/06/2023

Published: 16/06/2023

Case Study

# **ABSTRACT**

Meckel's Diverticulum is the most common anomaly of the gastrointestinal tract, found in almost 2% of the population, it rarely gives rise to symptoms and its discover usually incidental. Meckel's Diverticulum size more than 5 cm are classified as Giant Meckel's Diverticulum, are relatively rare and may be prone to complications especially for obstruction in adults. Phytobezoar is concretion of poorly digested fruits and vegetable fibres that is found in the Giant Meckel's diverticulum can be the cause of small bowel intestinal obstruction.

Herein we report a rare case of 16 years' adolescent boy was having Giant Meckel's Diverticulum containing Phytobezoar causing intestinal obstruction. We did explorative laparotomy and resection of the involved segment along with Giant Meckel's Diverticulum with ileo-ileal anastomosis was done.

Asian J. Res. Surg., vol. 6, no. 2, pp. 92-96, 2023

<sup>\*\*</sup> Fellow in Colorectal Cancer;

<sup>#</sup> Professor;

<sup>\*</sup>Corresponding author: E-mail: jatalhospital@gmail.com;

Keywords: Giant Meckel's diverticulum; phytobezoar; small bowel obstruction.

### 1. INTRODUCTION

Meckel's Diverticulum is an embryological disorder resulting from an incomplete obliteration of vitelline duct during 5-7<sup>th</sup> week of gestation. The most common complication of Meckel's Diverticulum in adults is intestinal obstruction [1,2]. It can result from serval mechanism such as, volvulus of the intestine around the fibrous band attached to the umbilicus, intussusception due to inverted Meckel's Diverticulum, entrapment of intestine by Mesodiverticular band or secondary to chronic diverticulitis [3,4].

"Phytobezoar is a vegetable ball defined as a concretion of poorly digested vegetables and fruit fibres that is impacted inside the Giant Meckel's Diverticulum. A Phytobezoar accounts for 4% causes of small bowel obstruction within the Giant Meckel's Diverticulum is extremely rare. The occurrence of small bowel obstruction due to a Phytobezoar within Meckel's Diverticulum is very uncommon and rarely reported. Only 7-10 cases have been reported in the literature" [5-7].

### 2. CASE REPORTS

A 16 years' adolescent boy was admitted in our centre, on 28<sup>th</sup> may 2008 with complaints of pain in abdomen, distension of abdomen &

constipation since last 3 days. On clinical examination abdomen was distended and bowel sounds were exaggerated. He was hemodynamically stable. X-ray KUB abdomen showed features of small bowel obstruction. Ultrasound abdomen showed distended bowel loops and minimal free in the abdomen. A diagnosis of small bowel obstruction was confirmed. The patient was taken for emergency laparotomy.

Intraoperatively dilated small bowel loops with a large Meckel's Diverticulum and the distal intestinal loops were collapsed. A Giant Meckel's Diverticulum of size 12x4 cm wide, and a hard mass was palpated at the region of Giant Meckel's Diverticulum causing obstruction of small bowel.

A resection and anastomosis was done and after cutting the layers of Giant Meckel's Diverticulum, we found a big concretion of Phytobezoar with undigested vegetable material seen. Large size and length of Giant Meckel's Diverticulum predisposed to concretion or a ball of vegetable Phytobezoar forms, a volvulus s around the axis of small bowel and followed by obstruction. Patient recovery was uneventful and discharge on 7<sup>th</sup> post-operative day (Figs. 1, 2, 3, 4).

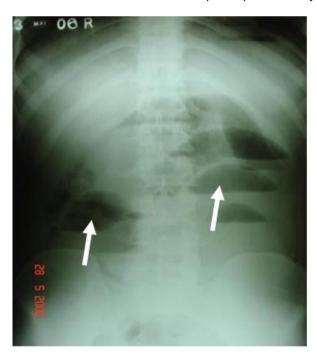

Fig. 1. Abdominal X-ray showing multiple air fluid levels

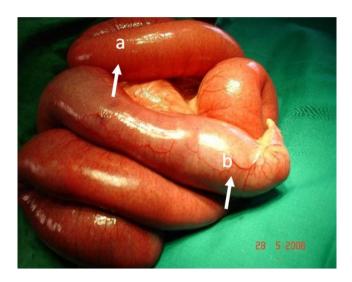

Fig. 2. Intra operative photographs a-Showing small bowel obstruction with b-Giant MD

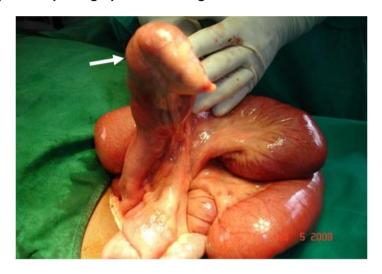

Fig. 3. Intra operative photographs Showing Giant MD of size  $12x4\ cm$ 

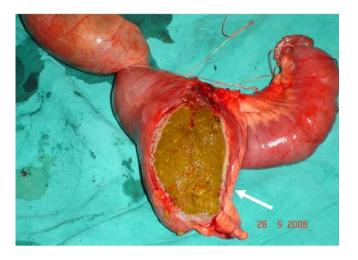

Fig. 4. Meckel's Diverticulum after cutting showing the Phytobezoar

### 3. DISCUSSION

The lifetime risk of complication in adult patients with Meckel's Diverticulum is usually 4-16%.

Complication differs according to age of the patient. In paediatric age lower GI bleeding is more common and in adult patients, Intestinal obstruction is the most compilation (40%).

"Bowel obstruction from Meckel's Diverticulum most commonly occur due to volvulus, intussusception, diverticulitis or incarceration of the Meckel's Diverticulum with in a littre's hernia" [6,7].

The term Bezoar comes from the Arabic "Badzehar" means counter poison or antidote. Excessive intake of fruits and vegetable fibres, can predispose to Phytobezoar formation. Bezoars have been reported between the age 1 and 56 years. Most common presentation age of 15-20 years and more common in 90% females due to psychiatric abnormalities or mental retardation [8,9].

"It is mandatory to arrange serval radiological investigation. Abort 50-70% of small bowel diagnosed obstruction are by abdominal radiography, showing dilated bowel loops and air -fluid levels. On ultrasonography examination bezoars appear as an intraluminal mass with a hyperechoic arclike surface and marked posterior acoustic shadows appears. CT demonstrate dilated small bowel loops and well defined round, intraluminal masses, CT scan is useful to localize the bezoars, perforation and obstruction" [5,6].

"Phytobezoar impaction in a Meckel's Diverticulum is very rare and should be treated by open explorative laparotomy for surgical treatment of small bowel resection along with Meckel's Diverticulum containing Phytobezoar and ileo-ileal anastomosis. This patient was an operative surprise" [6].

### 4. CONCLUSION

Phytobezoar impaction in a Meckel's Diverticulum. A rare cause of small obstruction n adults.

Most of the cases reported in the literature were treated through explorative laparotomy. For the treatment of this problem, a laparoscopic technique may be a superior alternative.

### CONSENT

As per international standard or university standard, patient(s) written consent has been collected and preserved by the author(s).

### ETHICAL APPROVAL

As per international standard or university standard written ethical approval has been collected and preserved by the author(s).

### **COMPETING INTERESTS**

Authors have declared that no competing interests exist.

### **REFERENCES**

- Xiang M, Mazer LM, Gupta A and Odom SR. Phytobezoar in a Meckel's Diverticulum Associated with Recent Adoption of a Paleolithic Diet. Austin J Surg. 2014;1(4): 1018.
- Bingham JR, Causey MW, Haque MI. Phytobezoar within Meckel's diverticulum: an unusual cause of intestinal obstruction. Am Surg. 2014;80:E94-96.
- 3. Plath F, Brock P, Hasse N, Liebe S, Arendt T. Vegetable stalk as a nidus for gallstone formation in a patient with a juxtapapillary duodenal diverticulum. Gastrointest Endosc. 2002;56:944-946.
- Engin O, Yildirim M, Yakan S, Coskun GA. Can fruit seeds and undigested plant residuals cause acute appendicitis.
   Asian Pac J Trop Biomed. 2011;1: 99-101.
- Bini R, Quiriconi F, Tello A, Fusca M, Loddo F, Leli R, Addeo A. Phytobezoar in Meckel's diverticulum: A rare cause of small bowel obstruction. Int J Surg Case Rep. 2012;3(5):161-3.

DOI: 10.1016/j.ijscr.2012.01.006 Epub 2012 Feb 3. PMID: 22382033; PMCID: PMC3316763.

 Hussein BA, Khammas A, Al-Ozaibi L, Abdallah A, Busharar H, Al-Mazrouei A, Badri F. Int J Surg Phytobezoar impaction in a Meckel's diverticulum; a rare cause of bowel obstruction: Case report and review of literature. Int J Surg Case Rep. 2017; 30:165-168.

> DOI: 10.1016/j.ijscr.2016.10.070. Epub 2016 Nov 3.PMID: 2801233

- Zello A, Kirschner D. Diagnosis of a rare pediatric case of small-bowel obstruction secondary to a phytobezoar in a Meckel's diverticulum aided by point-of-care ultrasound. Can. J. Emerg. Med. 2023; 25:244–247.
   Available: https://doi.org/10.1007/s43678-
- 8. Bini, Roberto, Quiriconi, Fabrizio, Tello, Aurelio, Fusca, Marcella, Loddo, Franca, Leli, Renzo, Addeo, Alfredo. Phytobezoar in Meckel's diverticulum: A rare cause of

023-00463-9

- small bowel obstruction. International Journal of Surgery Case Reports. 2012;3: 161-3.
- Available: 10.1016/j.ijscr.2012.01.006.

  9. Ballapalli HP, Telsang MV, Arumalla A. Phytobezoar at the Meckel's diverticulum presenting as small bowel obstruction: A rare case. J NTR Univ Health Sci [serial online]; 2013.

  [Cited 2023 May 24];2:285-7.

  Available:https://www.jdrntruhs.org/text.as

p?2013/2/4/285/122173

© 2023 Jatal et al.; This is an Open Access article distributed under the terms of the Creative Commons Attribution License (http://creativecommons.org/licenses/by/4.0), which permits unrestricted use, distribution, and reproduction in any medium, provided the original work is properly cited.

Peer-review history:
The peer review history for this paper can be accessed here:
https://www.sdiarticle5.com/review-history/101644